

THE ELECTRONIC LIBRARY OF TRAUMA LECTURES

THE ELECTRONIC LIBRARY OF TRAUMA LECTURES

Maxillofacial and Ocular Injuries



Objectives

At the conclusion of this presentation the participant will be able to:

- Identify the key anatomical structures of the face and eye and the impact of force on those structures.
- Discuss assessment priorities for a patient with maxillofacial and ocular injuries.
- Prioritize the care of a patient with facial and ocular injuries.
- Discuss psychosocial support for a patient with maxillofacial and ocular injuries.

Mechanism of Injury

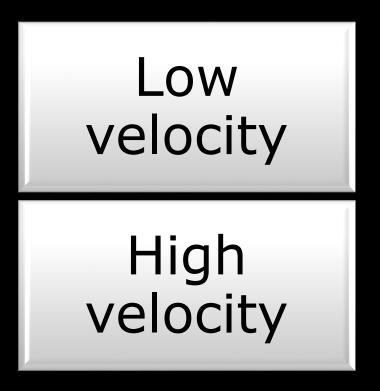



Pathophysiology

 Bones of face make up the most complex skeletal area of the body.

Ę

 Maxillofacial fractures result from either blunt or penetrating trauma.

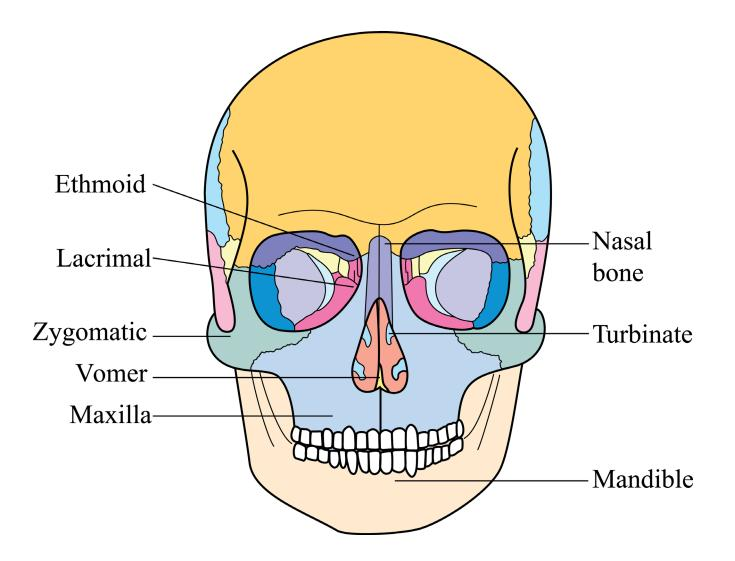

Pathophysiology

- 'G' force is a measure of acceleration not produced by gravity
- High Impact:
 - Supraorbital rim 200 G
 - Symphysis Mandible –100 G
 - Frontal 100 G
 - Angle mandible 70 G
- Low Impact:
 - Zygoma 50 G
 - Nasal bone 30 G



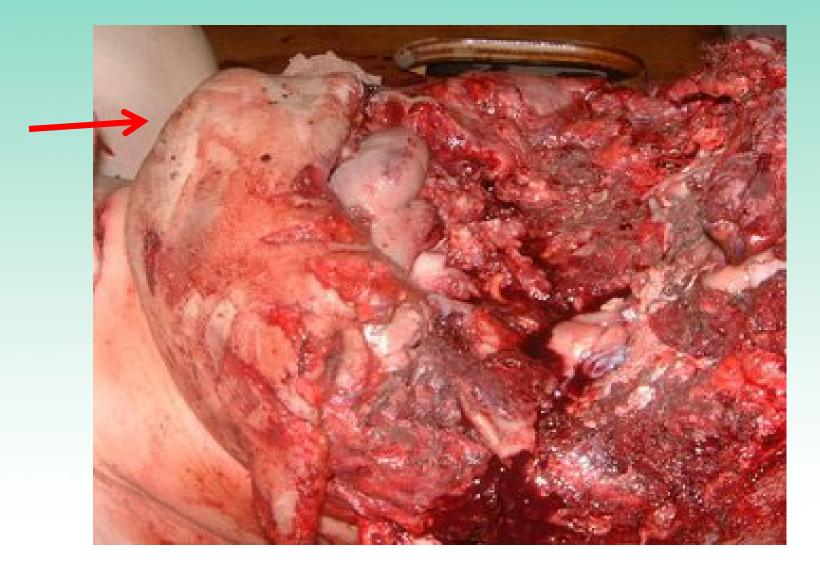





Etiology

60% of patients with severe facial trauma have multisystem trauma and the potential for airway compromise.

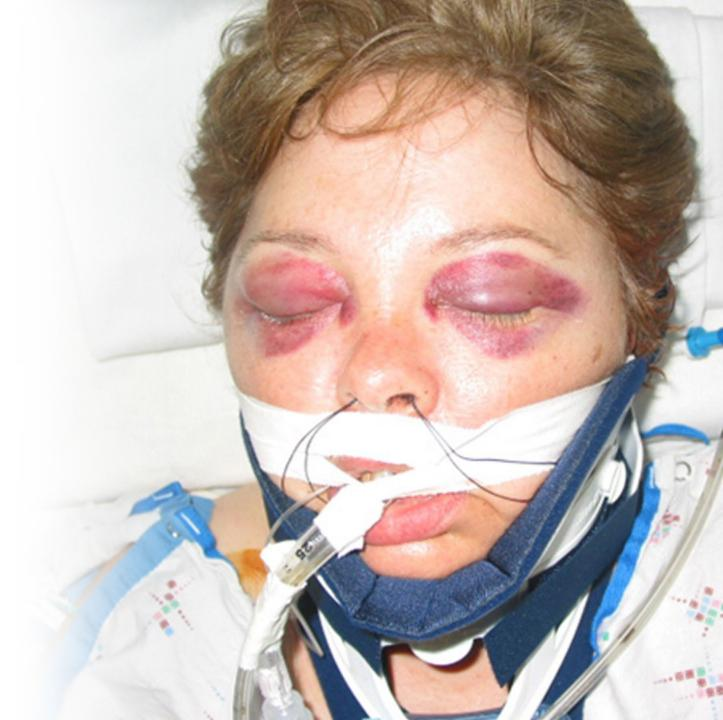



Etiology

- Approximately one quarter of women with facial trauma are victims of domestic violence.
 - Index of suspicion increases if an orbital wall fx is present.
- Approximately one quarter of patients with severe facial trauma will develop Post Traumatic Stress Disorder.

Ocular Structures

Ē

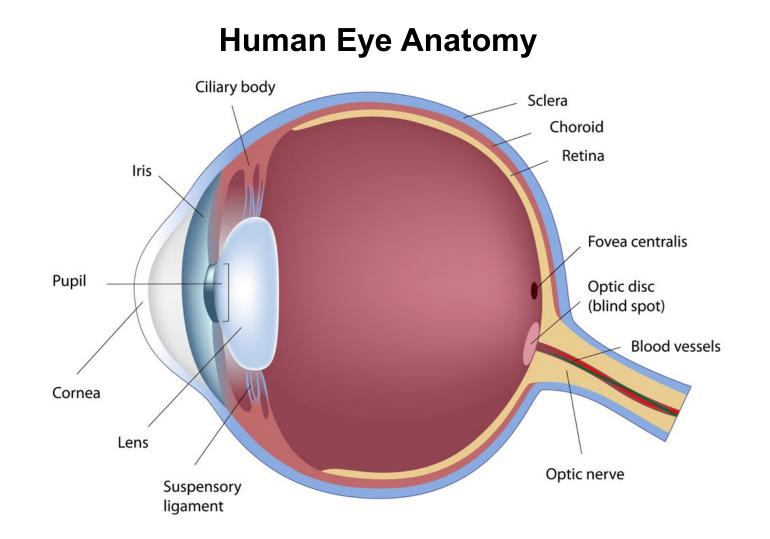

Bony Orbit

Roof

Ē

- Frontal bone
- Sphenoid
- Medial wall
 - Maxilla
 - Lacrimal, ethmoid
 - Body of sphenoid
- Floor
 - Maxilla
 - Palatine
 - Zygoma
- Lateral
 - Zygoma and greater sphenoid

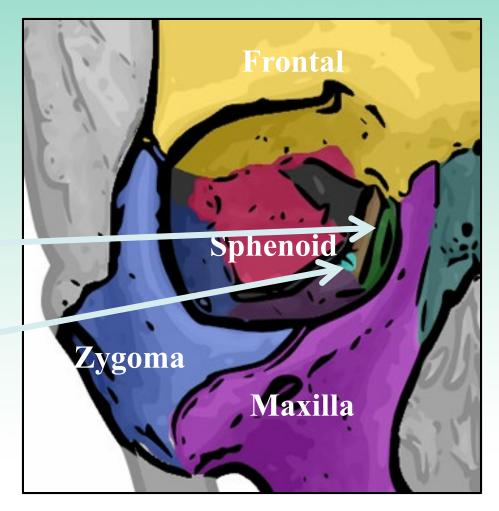

Je at uwo at English Wikipedia., CC BY 2.5, via Wikimedia Commons

Cranial Nerves

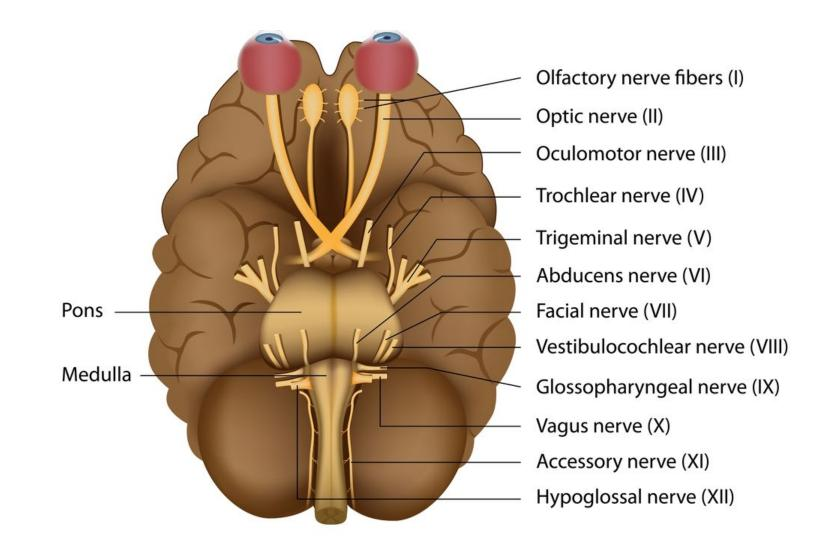



Orbital Fractures

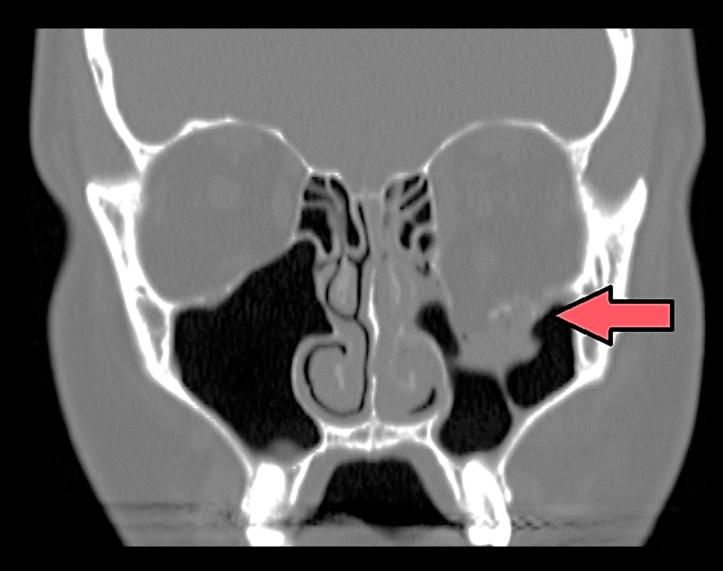

Orbital Fractures

- Usually through floor or medial wall
- Enophthalmos
- Anesthesia
- Diplopia
- Infraorbital stepoff deformity
- Subcutaneous emphysema

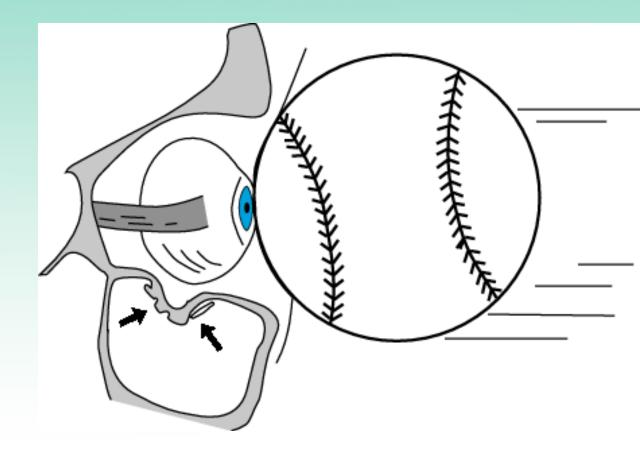

Lipa, et al. (2015)

Orbital Fractures

Symptoms

F

- Periorbital swelling
- Crepitus
- Proptosis
- Ophthalmoplegia
- Enophthalmos
- Palpable defects
- Assess for globe injury
- Avoid nose blowing
- Assess for entrapment

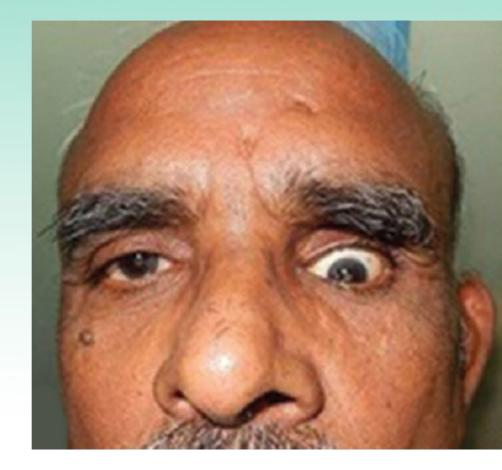

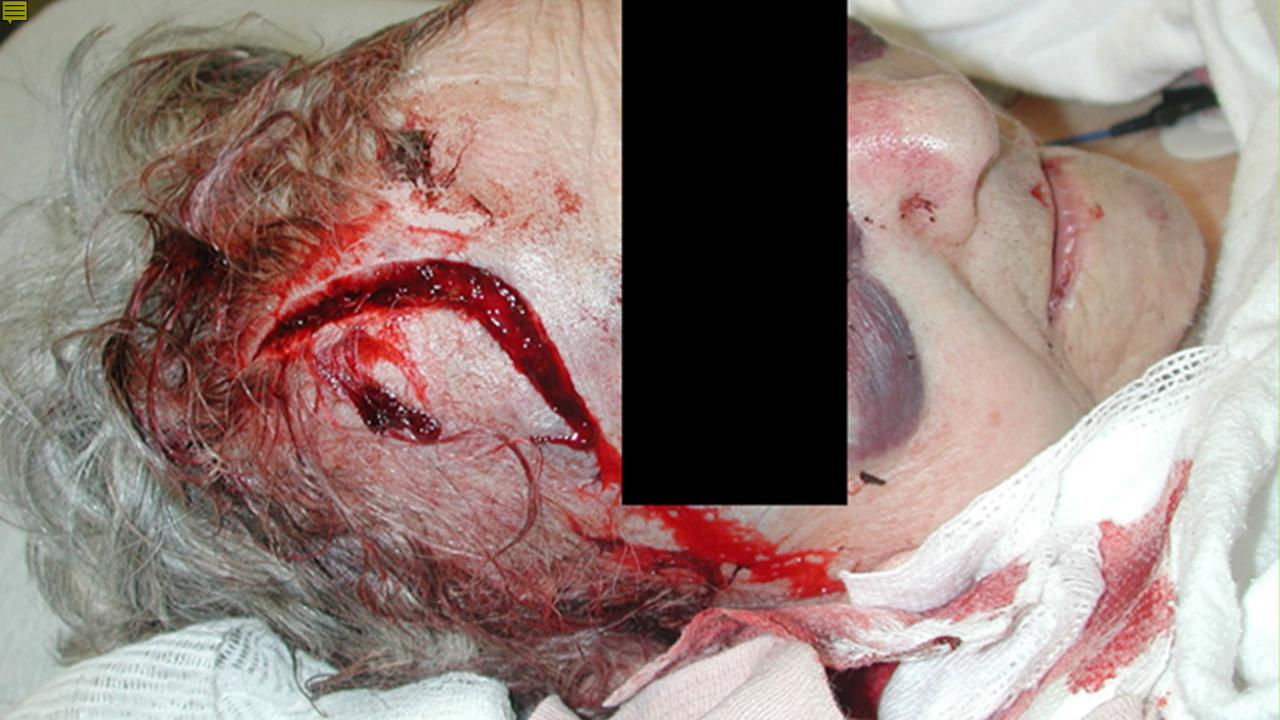



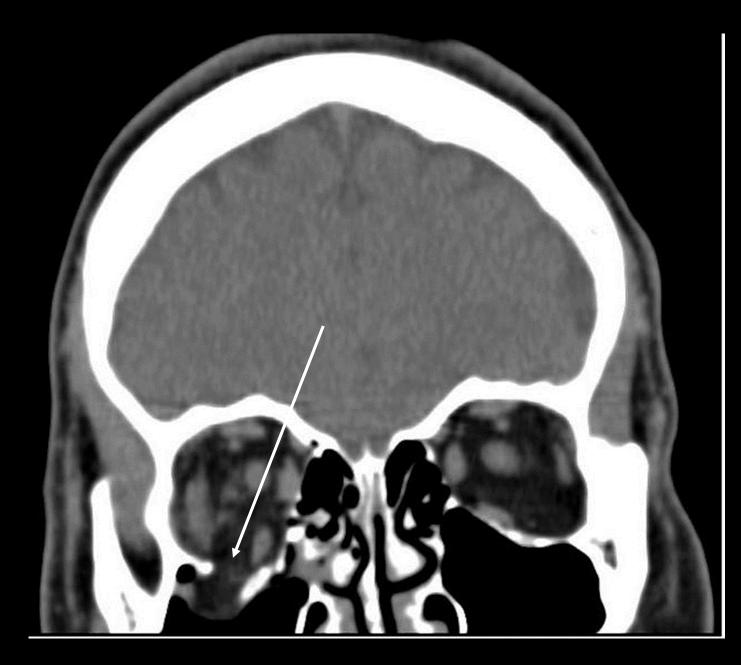

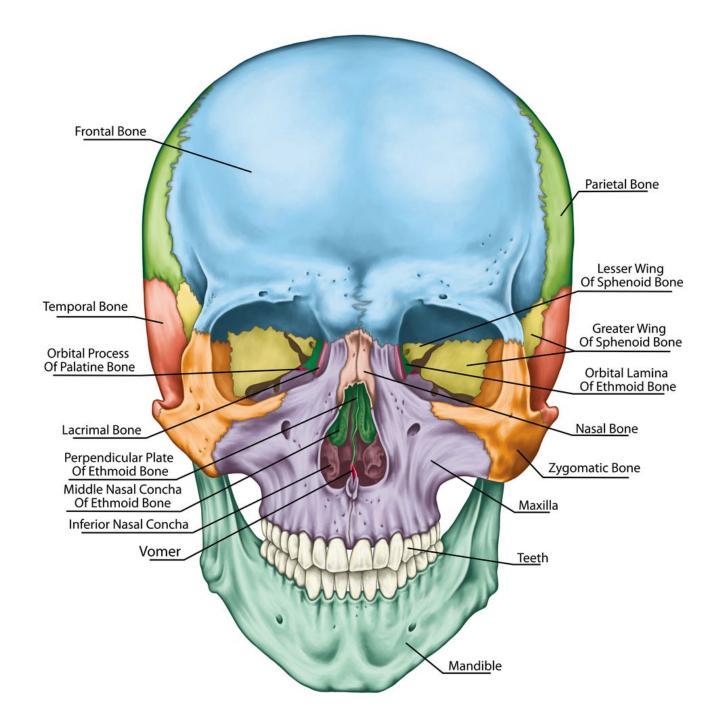

Facial Structures

LeFort I Fracture

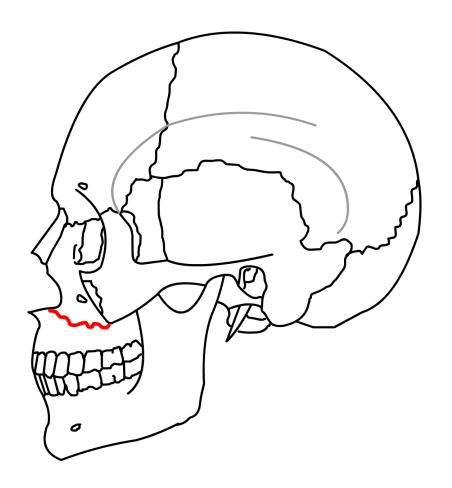

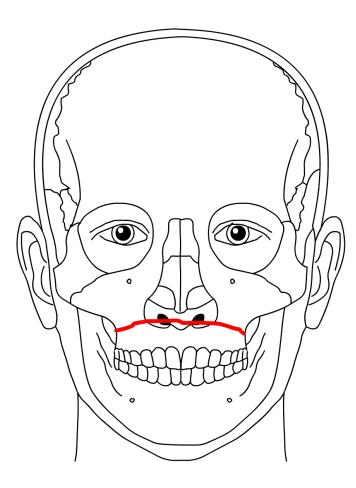

LeFort II Fracture

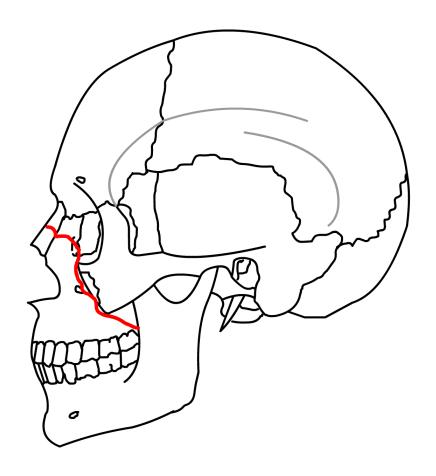

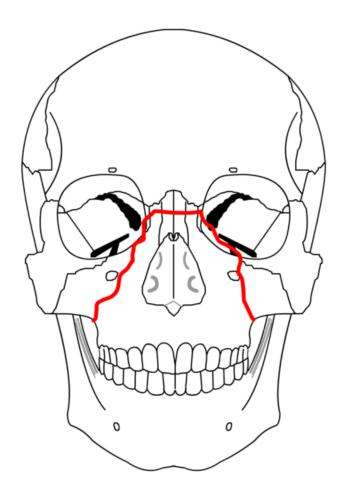

LeFort III Fracture

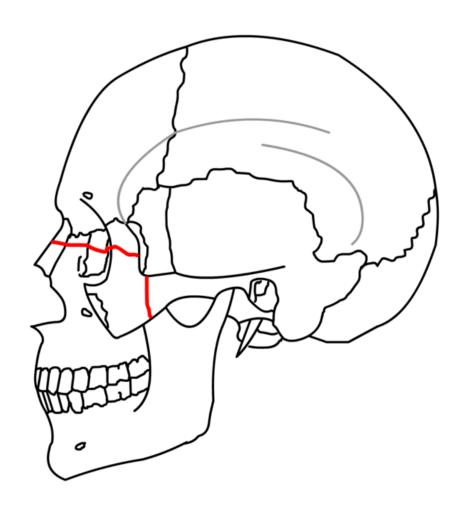

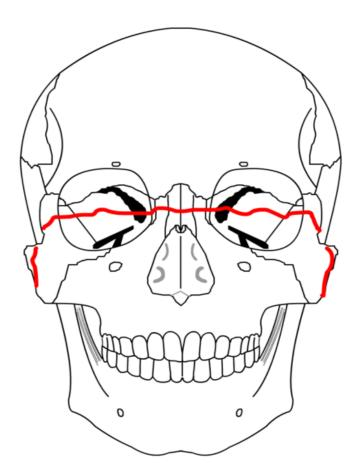

Le Fort III Fracture

- Periorbital hematoma
- Racoon eyes
 suggestive of basal
 skull fracture.
- Inappropriate placement of nasogastric tube.

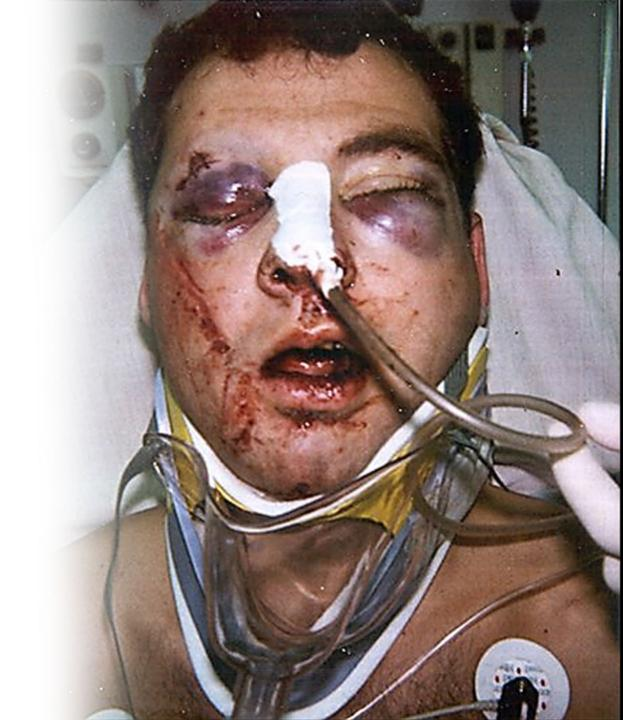



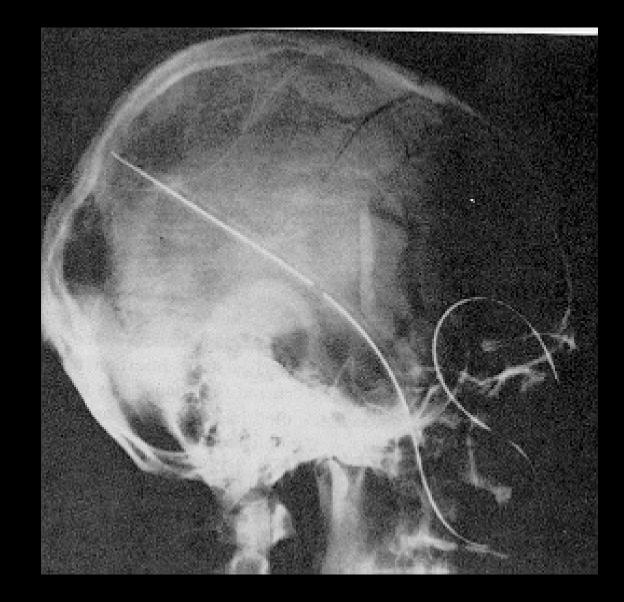

Tripod Fracture

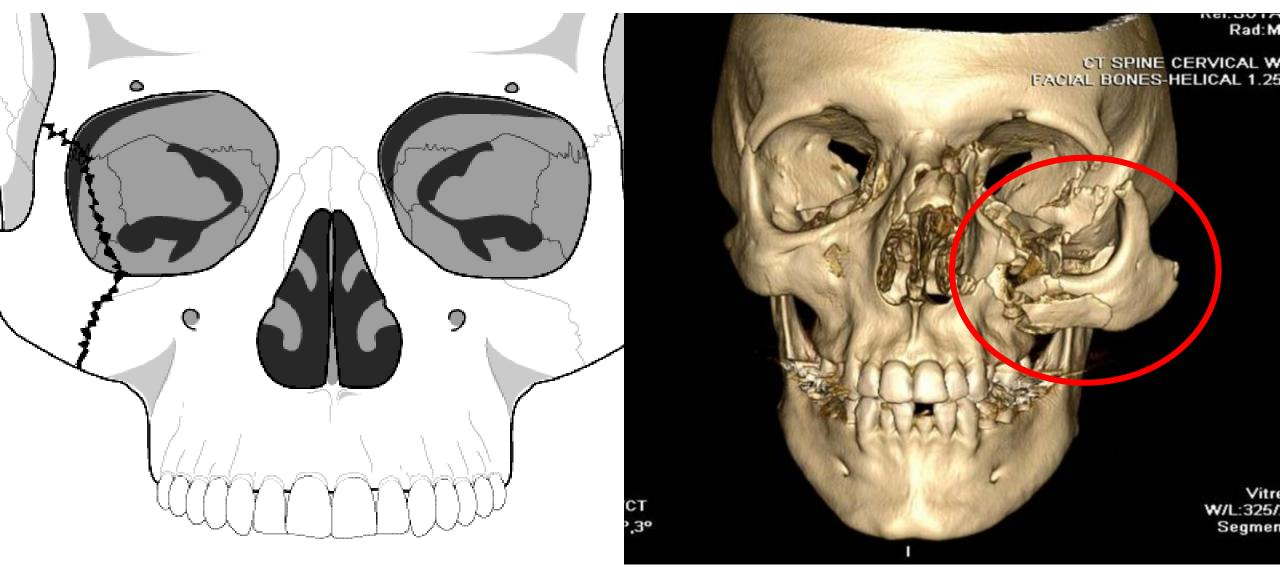

Ę

Orbitozygomatic Fractures

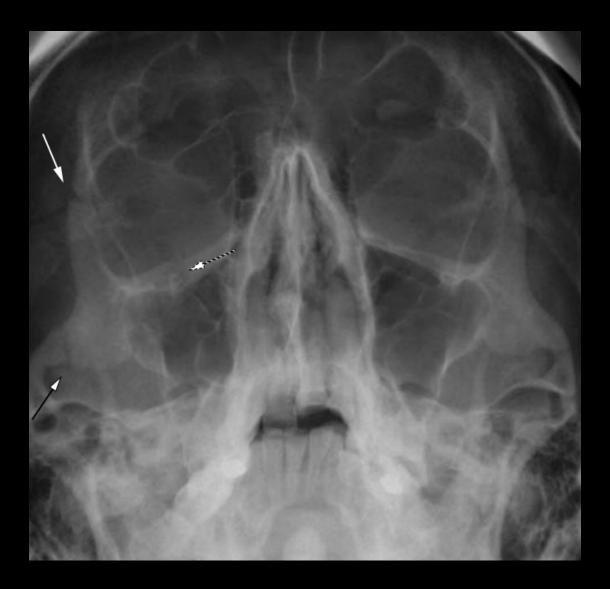

- Complex fractures of the zygoma and orbital floor.
- May have double vision, ocular proptosis or enophthalmos.
- Must assess for entrapment of extraocular muscles.
- Surgical management directed at decompression of entrapped muscles and anatomic realignment of zygoma.

Naso-Ethmoidal-Orbital Fracture

- Fractures that extend into the nose through the ethmoid bones.
- Associated with lacrimal disruption and dural tears.
- Suspect if there is trauma to the nose or medial orbit.
- Patients complain of pain on eye movement.

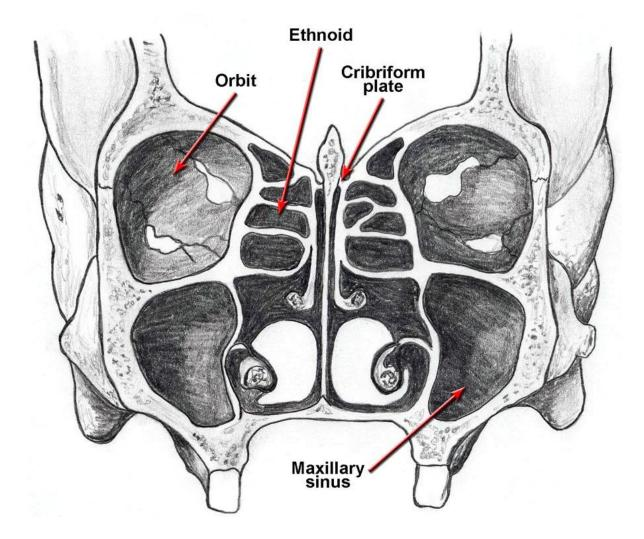



Mandibular Fractures

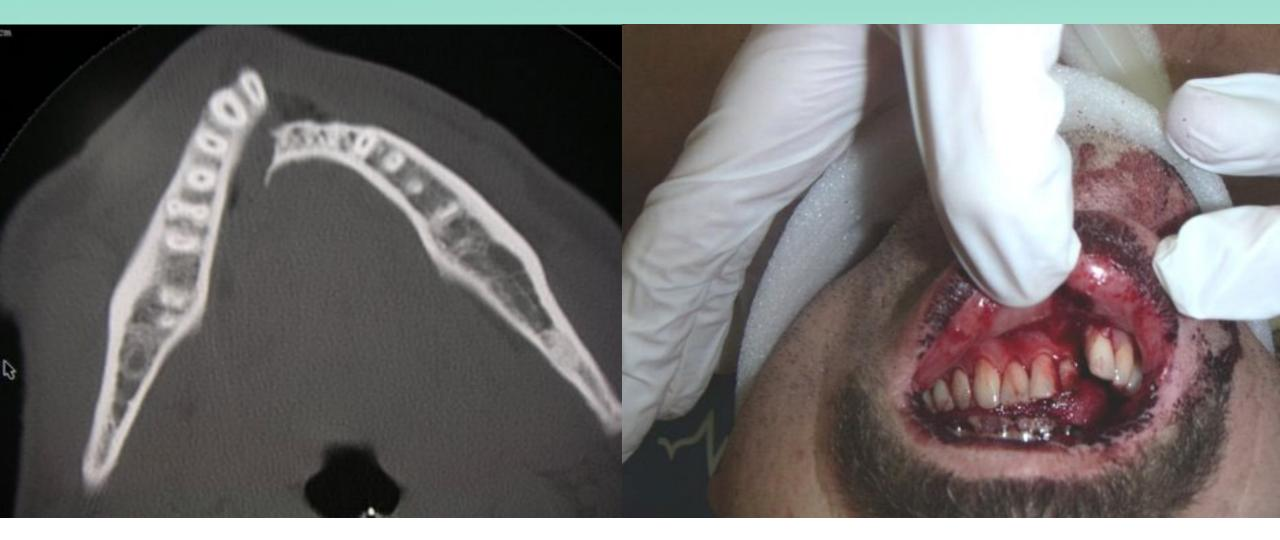



Mandible Fractures

- Pain
- Malocclusion
- Separation
- Inability to open mouth
 - Tongue blade test

Tongue Blade Test

• Screening test

F

- Have patient bite tongue blade
- Rotate blade laterally
- 96% sensitive for mandibular fx



CTRONIC LIBRARY OF TRAUMA

Treatment

Maxillofacial Injuries General Assessment

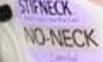

- ABC's
- Assess for symmetry of facial structures
 - Assess for paresthesias
 - Assess symmetry of facial movements
- Assess the ears, nose and oral cavity for occult lacerations, hematomas
- Palpate for crepitus, tenderness or deformity
- Assess sense of smell

Ocular Assessment

- Visual acuity
- Pupil assessment
- Extraocular movements
- Eye position and movement
- Intraocular pressure

Physical Examination

- Inspect open wounds for foreign bodies.
- Palpate the entire face.
- Inspect the nose.
- Inspect nasal septum for septal hematoma, CSF or blood.
- Palpate nose for crepitus, deformity and subcutaneous air.
- Palpate the zygoma along its arch and its articulations with the maxilla, frontal and temporal bone.

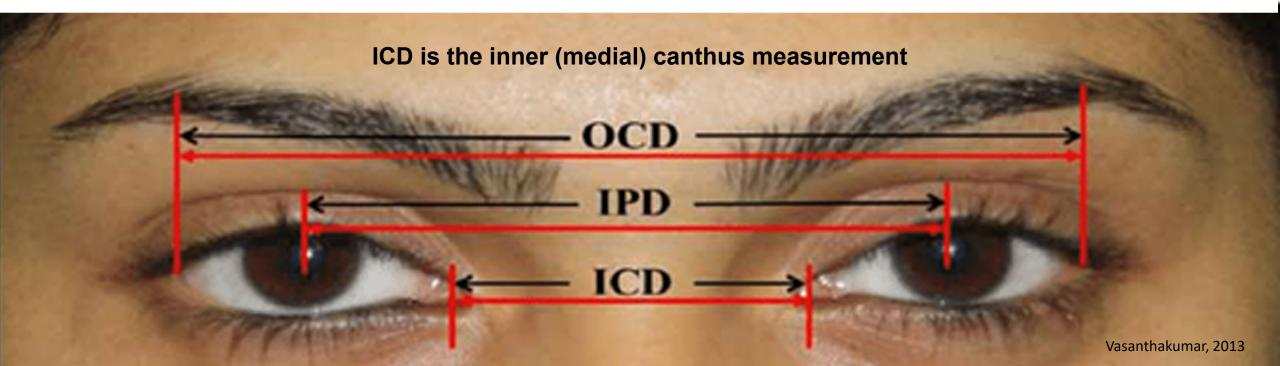

Physical Examination

- Inspect the teeth
- Intraoral examination:
 - Check for lacerations
 - Stress the mandible
 - Tongue blade test
- Palpate the mandible for tenderness, swelling and step-off

Physical Examination

- Check visual acuity
- Check pupils for roundness and reactivity
- Examine the eyelids for lacerations
- Test extra ocular muscles
- Palpate around the entire orbits



ALTERNIE The Hospital of to ask if you h documentation your without for decisions where to the hospital.

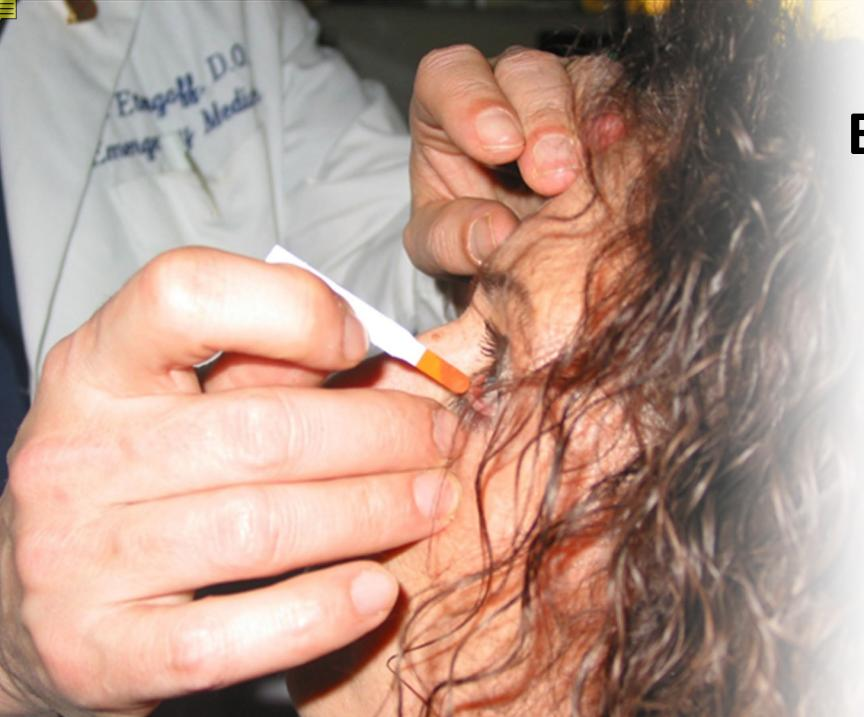

Physical Examination

- Examine the cornea for abrasions and lacerations.
- Examine the anterior chamber for blood or hyphema.



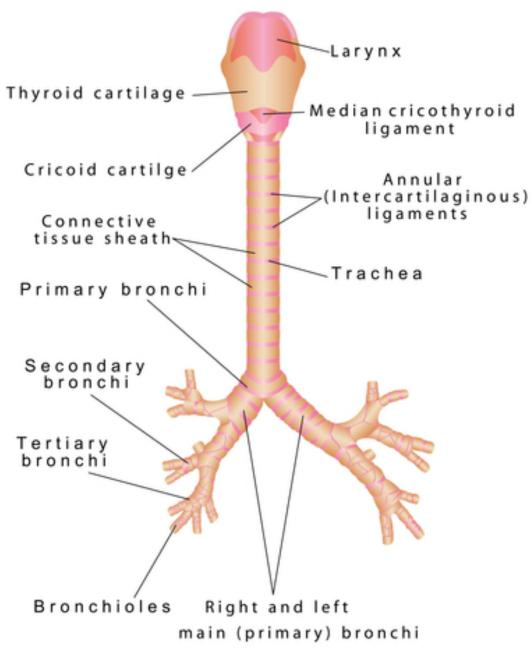

Airway Management

- Protect and maintain airway
 - Pull tongue forward with padded forceps or sutures
 - Endotracheal intubation
 - Anticipate need for cricothyroidotomy
- Prevent aspiration
- Ensure adequate oxygenation and ventilation

Airway Management

- Protection of airway
- Keep HOB elevated
- Aggressive pulmonary toilet
- Frequent suctioning



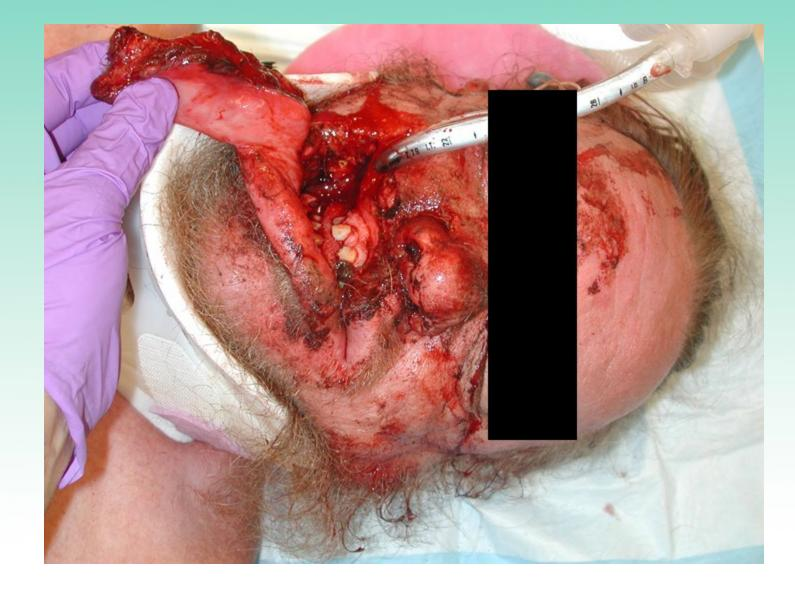





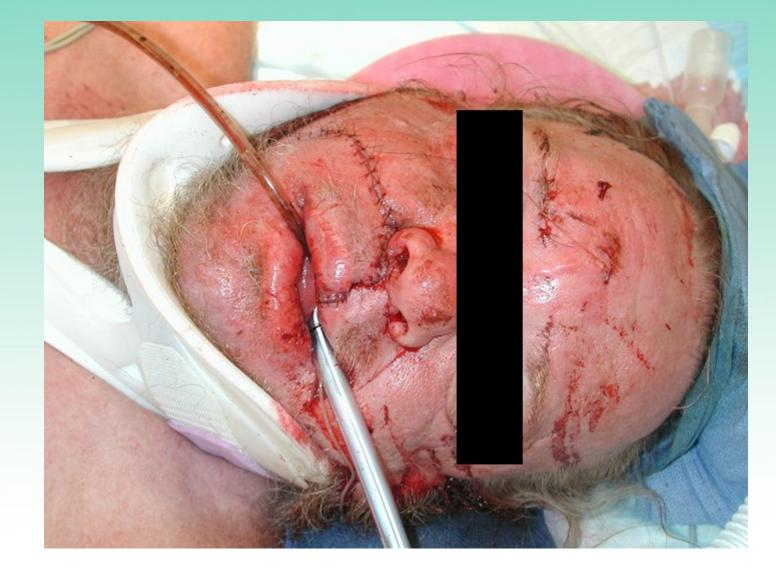



- Control hemorrhage
 - Direct pressure
 - Nasal and oral packing
 - Reduce fractures
- Restore intravascular volume
- Anticipate intracranial injury and need for intervention
 - Serial neurologic exams

Nutrition Management

- Early initiation of enteral feeding
- Keep HOB elevated
- Evaluate for swallowing dysfunction prior to oral feeding
- Wire cutters at bedside at all times

Prevention of infection

Ē

- Perioperative antibiotics
- Frequent oral lavage
- Minimize nasal packing and tubes
- Decongestants
- Avoid blowing nose
- Avoid foreign bodies or instrumentation in nares or ear canal



- Protect eyes from further injury
- Pain management
- Early Rehab Consult



Direct Eye Trauma

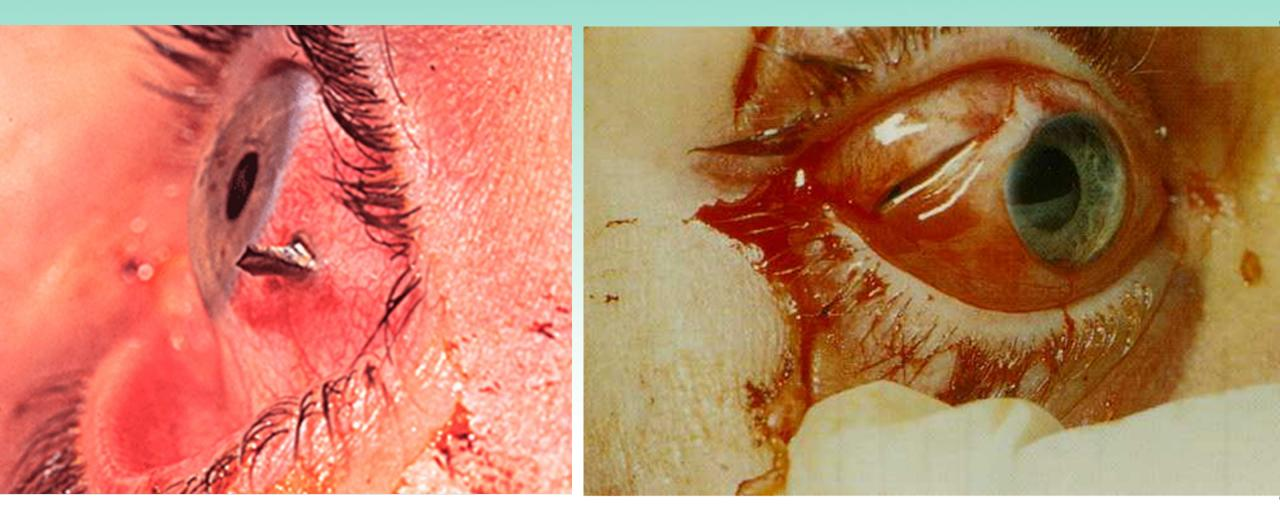



Blast Injury: Thermal Injury

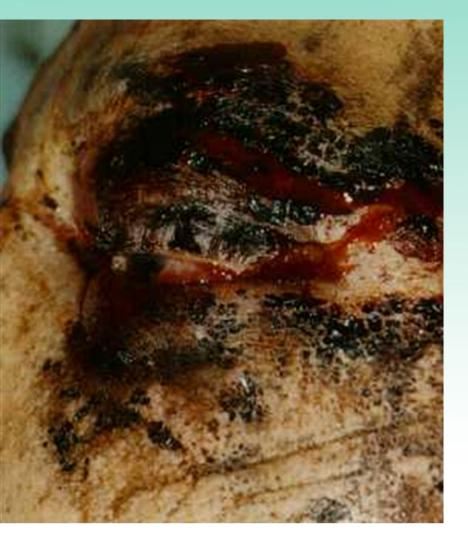

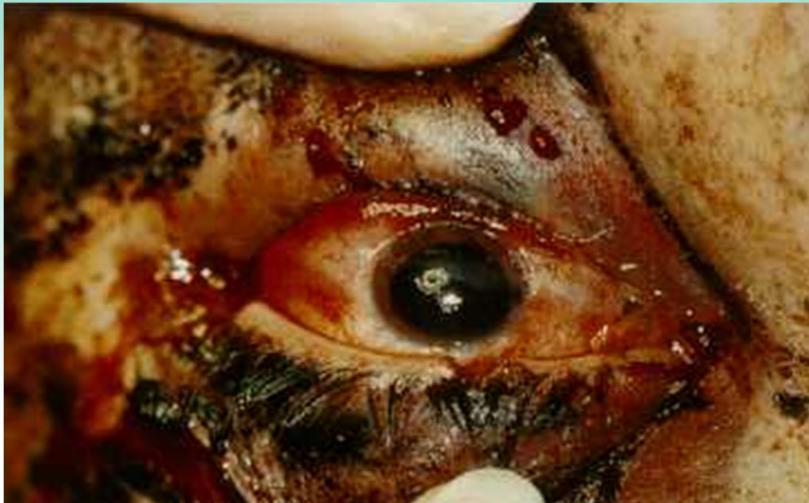



Thermal Injury

- Eye is usually spared
- Corneal exposure may occur as burn heals and skin contracts

Corneal Abrasion

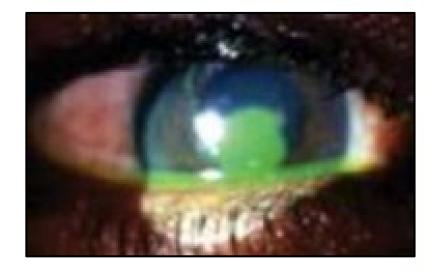

Chemical Burns

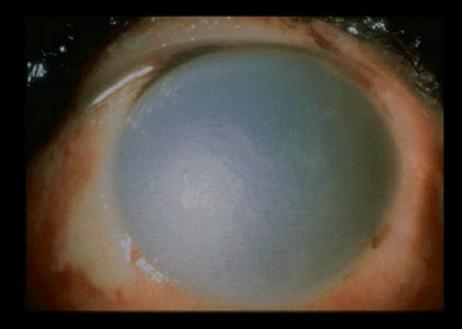

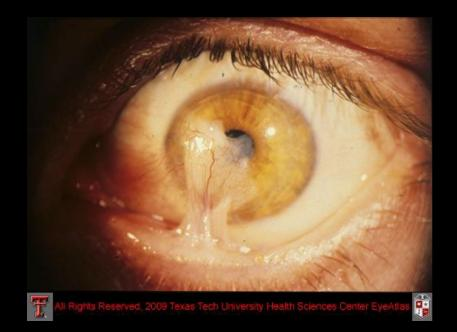

Traumatic Hyphema

- Limit activity
- Keep HOB elevated
- Protect the eye
- Monitor intraocular
 pressure
- Cycloplegic agents
- Monitor for re-bleeding
- Avoid NSAIDS and anticoagulants
- Topical aminocaproic acid

Lid Laceration

REFER for

•

- Depth
- Extensive tissue loss
- **REFER for location**
 - Medial
 - Margin

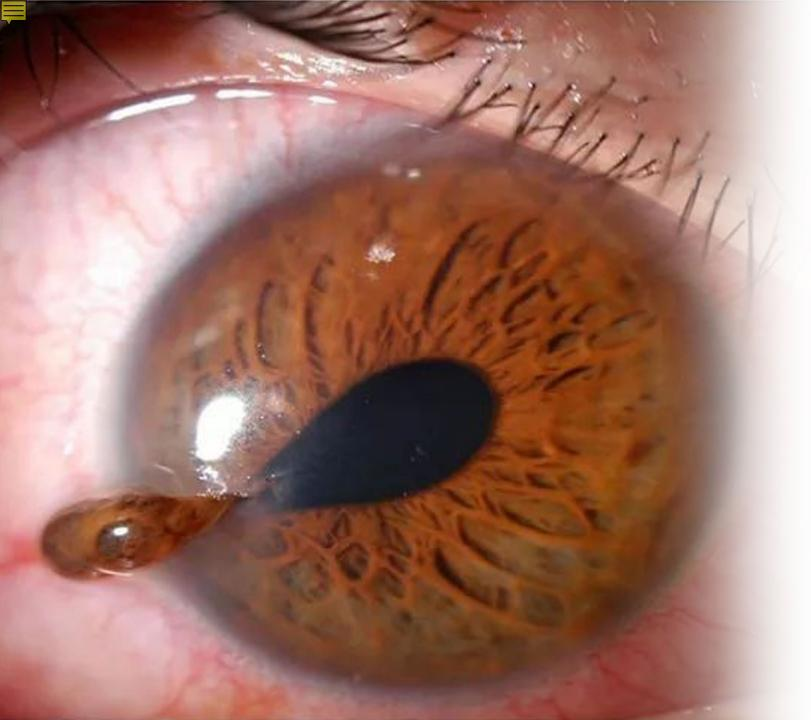

Ruptured Globe

- Penetrating
- Blunt
- Urgent opthomology consult
- NPO

Open Globe

Tetanus

Ę

- Antibiotics
- Minimize additional damage
- Avoid increasing
 intraocular pressure

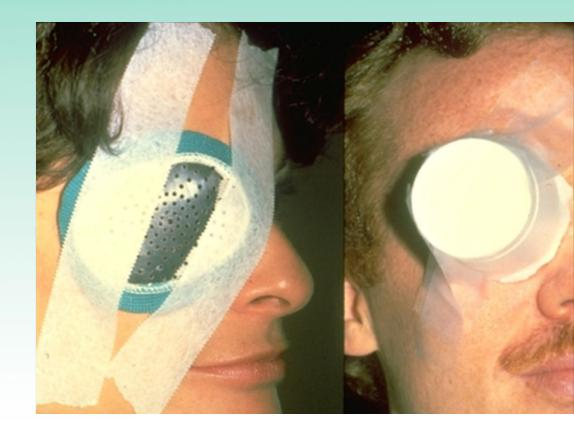



Sympathetic Ophthalmia

- Inflammatory condition
- Common after penetrating injury or ruptured globe
- Occurs 5 days to many years after injury
- Results in loss of vision of uninjured eye
- Prevented by early enucleation of injured eye



Psychosocial Support

- Provide communication aids
- Frequent positive reinforcement
- Early referrals to psychiatric liaisons or counselors
- Early referrals to community agencies for the blind
- Referrals for home safety evaluations
- Referrals to local and state agencies for financial assistance



Patient and Family Education

- Reinforce surgical plan of care
- Medications

Ę

- Nutrition management
- Wound care
- Tracheostomy care
- Avoid direct sunlight for 6-12 months
- Use of cosmetics



Summary

- Facial and ocular trauma requires a comprehensive multidisciplinary team to maximize outcomes.
- Early incorporation of rehabilitation services is necessary for functional recovery.
- Overall prognosis of reconstruction may take months or years.

